

PTCA REPORT

Pt. Name	: Mr. Abdul Latif	Age/Sex	: 65Y/M
PTCA No.	: P-7718	Date	: 14/07/2026
Reg. No.	: 26024674	IPD No.	: 26008634
Consultant	: Dr. Rahul Gupta	Performing	: Dr. Rahul Gupta

PTCA (S) : LCX
Indication : CAD / ACS / PWMI
Cate : Right Radial Artery

Procedure details

Lesion : Distal 100%, thrombus++
Guiding Catheter : EBU 3.5 (6F)
Guide wire : BMW Extra Floppy 0.014" X 190cm
Pre Dilatation : Artimes PTCA Balloon 2.0 X 12mm Inflated upto 14atm
Stent : Promus Primer 2.50 X 28mm Deployed upto 09atm (Mid to Distal)
Promus Primer 2.75 X 20mm Deployed upto 09atm (Proximal to Mid)

Boston Scientific
Promus PREMIER™
2.50mm x 28mm
GTIN 08714729828570
REF H7493925128250
2027-07-23
LOT 37138534
(01)08714729828570
(17)270723(10)37138534

Boston Scientific
Promus PREMIER™
2.75mm x 20mm
GTIN 08714729828464
REF H7493925120270
2027-09-04
LOT 37508213
(01)08714729828464
(17)270904(10)37508213

Post Dilatation Done.

Note:- Risk of Restenosis (1-2% with Drug Eluting Stent)
Risk of Stent Thrombosis 1% with All Stent.


Dr. Rahul Gupta (MD, DM, FACC, FESC, FSCAI)
Sr. Consultant Interventional Cardiologist



Gheesibai Memorial

MITTAL HOSPITAL
& RESEARCH CENTRE



Pushkar Road, Ajmer - 305004
Ph. (0145) 2603603 (6 Lines)
Mob : 8003053111 Fax : 2603608
Email : info@mittalhospital.com
Web : www.mittalhospital.com

CORONARY ANGIOGRAM REPORT

Name: Mr. Abdul Latif

Reg. No.: 26024674

IPD No.: 26008634

Age: 65Y/M

Cath. No. : A-14991

Cath. Date: 14/07/2026

Indication

: CAD / ACS / PWMI

Procedure Details

Route

: Right Radial Artery

Catheters

: Tiger 5F

Contrast

: Nonionic

Aortic Pressure

: 130/70 mmHg

Coronary Angiography

Dominance

: RCA

LMCA

: Normal

LAD

: Proximal to mid 80-85%

D-I

: Ostio - Proximal 80-85%

LCX

: Distal 100%, thrombus++

RCA

: Mid 70-75%

Recommendation

: Primary PTCA + Stenting to LCX (Two DES)

Dr. Rahul Gupta (MD, DM, FACC, FESC, FSCAI)
Sr. Consultant Interventional Cardiologist

Coronary Angiogram

Date : 14/7/2026 Time : AM ☐ PM ☐
 Cath No. : A-14771

Patient : Ms/Mrs/Mr. Abdul Latif
 Name Age 65y Sex : M ☒ F ☐
 Patient ID : 26024674 IPD No. 2608634

Consultant's Name : Dr. Rahul Gupta



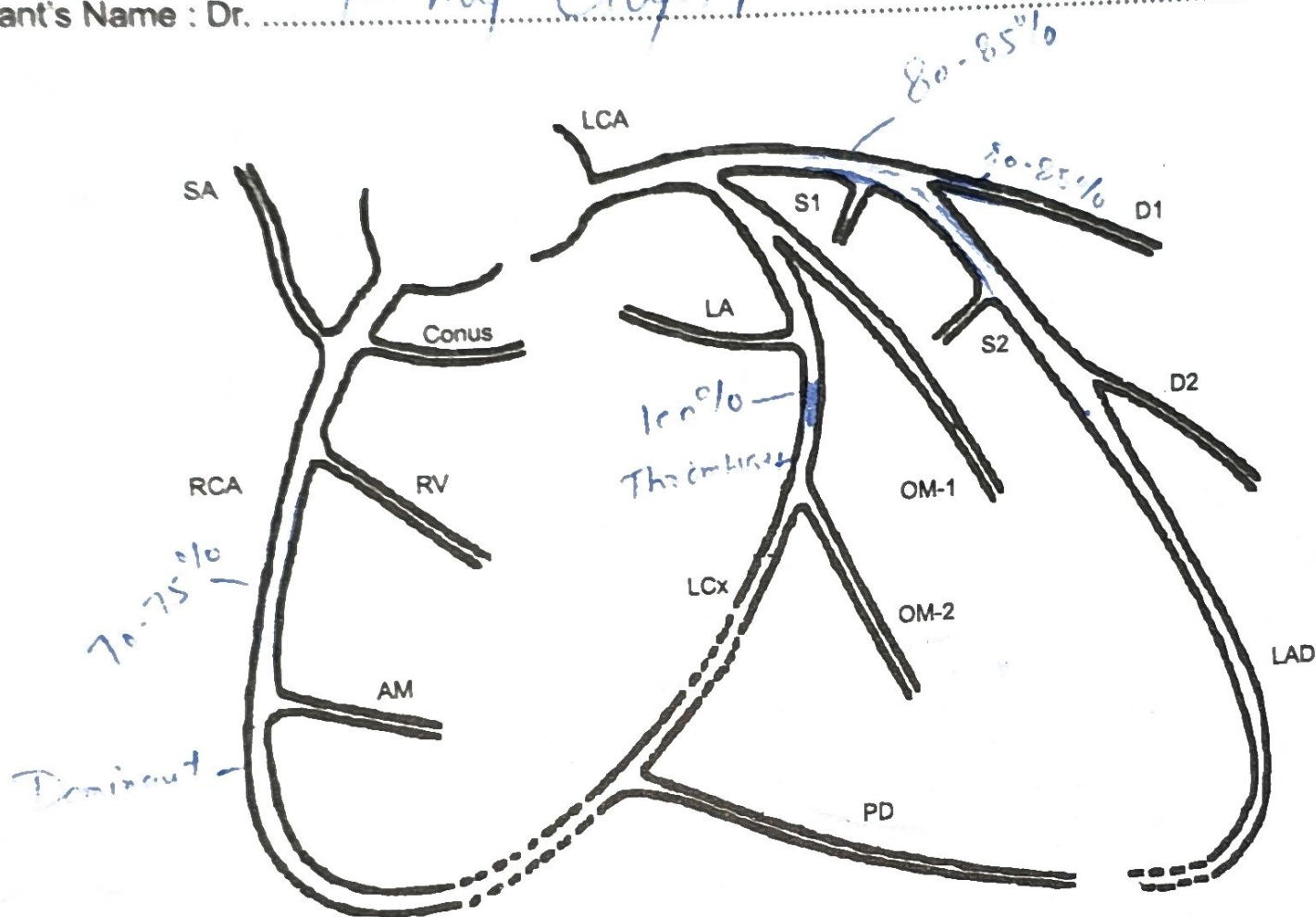

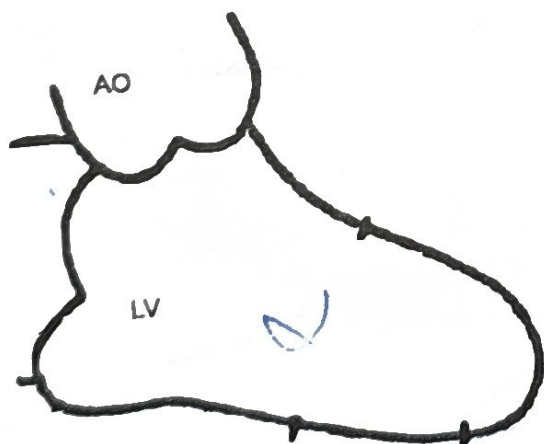

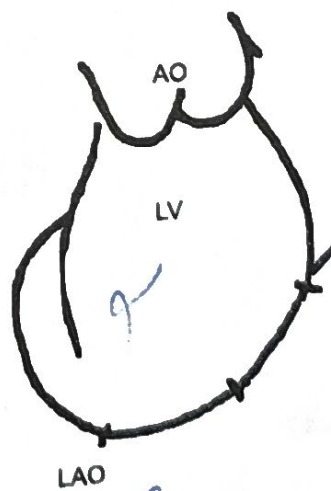

EDV ESV EF
 Signature of Cardiologist
 Name : Dr. Rahul Gupta